

Antemortem detection of PrP^{CWD} in preclinical, ranch-raised Rocky Mountain elk (*Cervus elaphus nelsoni*) by biopsy of the rectal mucosa

Terry R. Spraker, Kurt C. VerCauteren, Thomas Gidlewski, David A. Schneider, Randy Munger, Aru Balachandran, Katherine I. O'Rourke¹

Abstract. Antemortem biopsy of the rectal mucosa was evaluated as a method for the preclinical diagnosis of chronic wasting disease (CWD) in a herd of ranch-raised Rocky Mountain elk (*Cervus elaphus nelsoni*) quarantined because of exposure to CWD. Biopsy samples were obtained from 41 elk during the winter of 2005–2006 and from 26 elk from that herd still alive and available for testing during the winter of 2006–2007. Samples were examined for PrP^{CWD}, the protein marker for CWD infection, by immunohistochemistry. PrP^{CWD} was detected in follicles of the rectoanal mucosa-associated lymphoid tissue in biopsy samples from 1 elk with clinical signs of chronic wasting disease and 5 clinically normal elk. The diagnosis was confirmed in all 6 animals by postmortem analysis of brain and peripheral lymph nodes. PrP^{CWD} was also observed in the submucosal plexus and myenteric plexus of the enteric nervous system, and in close association with nonmyelinated mucosal and submucosal nerve fibers. In antemortem rectal biopsy samples from positive animals, immunostaining was consistently observed in approximately 60% of the mucosa-associated lymphoid tissue follicles if 10 or more total follicles per biopsy were present for evaluation. Most antemortem biopsy samples obtained from elk younger than 6.5 years contained at least 10 follicles per rectal mucosal biopsy. These findings support the analysis of antemortem biopsy of the rectal mucosa samples as part of an integrated strategy to manage chronic wasting disease in Rocky Mountain elk.

Key words: Antemortem diagnosis; chronic wasting disease; elk; transmissible spongiform encephalopathy.

Introduction

Chronic wasting disease (CWD), a transmissible spongiform encephalopathy, has been reported in captive and free-ranging mule deer (*Odocoileus hemionus*), white-tailed deer (*Odocoileus virginianus*), Rocky Mountain elk (*Cervus elaphus nelsoni*), and moose (*Alces alces shirasi*).^{3,22,26,27} Chronic wasting disease has been a devastating disease in the captive elk industry. An estimated 12,000–14,000 captive elk have been killed in the last 8 years in attempts to control CWD. Several thousand free-ranging mule deer, white-tailed deer, and elk also have been killed through liberalized hunting and targeted sharpshooting in attempts to reduce the disease prevalence in the wild. Since captive cervids cannot be ruled out

as a source of CWD infection for free-ranging cervids, eradication of CWD in captive herds is likely to be critical in controlling the spread of this disease. An accurate antemortem diagnostic test to identify preclinical CWD-infected elk is essential to the success of management strategies aiming to control and eradicate CWD.

An abnormal isoform (PrP^{CWD}) of the host prion protein is a reliable marker for CWD in white-tailed deer,²² mule deer,²³ and Rocky Mountain elk.²⁰ PrP^{CWD} and the corresponding abnormal prion protein PrP^{Sc} in sheep accumulate in lymphoid tissues during the prolonged preclinical stage of disease, providing the basis for antemortem testing in these species.^{21,25,28} Preclinical tests for scrapie in domestic sheep include biopsy of lymphoid tissues from the palatine tonsil,²⁴ third eyelid,¹⁴ and rectal mucosa.^{5,6} Similar preclinical tests have been described for mule deer using biopsy of the palatine tonsil and rectal mucosa.^{25,28} An immunohistochemical study²¹ of rectoanal mucosa-associated lymphoid tissue (RAMALT) collected postmortem from elk suggested that antemortem diagnosis may be possible in cases with preclinical disease. The present study assessed the feasibility of obtaining suitable antemortem rectal biopsies of RAMALT from a mixed-age herd of Rocky Mountain elk with known exposure to CWD.

From the Colorado State University Diagnostic Laboratory, College of Veterinary Medicine, Colorado State University, Fort Collins, CO (Spraker); the National Wildlife Research Center, Wildlife Services (VerCauteren) and Veterinary Services (Gidlewski, Munger), U.S. Department of Agriculture, Animal and Plant Health Inspection Service, Fort Collins, CO; Agricultural Research Services, U.S. Department of Agriculture, Pullman, WA (Schneider, O'Rourke); and the OIE and National Reference Laboratory for Scrapie and CWD, Canadian Food Inspection Agency, Nepean, ON, Canada (Balachandran).

¹Corresponding Author: Katherine O'Rourke, USDA, ARS ADRU, 3003 ADBF, Pullman, WA 99164. katherine.o'rourke@ars.usda.gov

Table 1. Chronic wasting disease (CWD) in a herd of captive Rocky Mountain elk.*

Elk tag	Sex	<i>PRNP</i> codon 132	RAMALT-positive follicles (%)	RAMALT score†	Date Dx CWD	Age at death (years)	Clinical signs	Obex score‡
P906	Bull	MM	ND	ND	May 2002	3	Yes	4
P902	Bull	MM	ND	ND	Apr 2003	4	Yes	4
ORL9	Bull	MM	ND	ND	Dec 2003	1.5	Yes	4
Y20	Cow	LM	ND	ND	May 2004	6	Yes	4
Y927	Bull	MM	ND	ND	Dec 2004	4.5	Yes	4
Y167§	Bull	MM	82.5	4	Oct 2005	5	Yes	4
B162§	Cow	MM	25.0	2	Oct 2005	5	No	4
OR4L§	Bull	MM	66.7	4	Dec 2005	3.5	No	3
OR7L§	Bull	MM	60.0	4	Feb 2006	3.5	No	3
OR6L§	Cow	MM	58.3	4	Jan 2007	5.5	No	3
W60/A2	Bull	MM	ND	ND	Jan 2007	2.9	No	3
W400§	Bull	MM	100.0	4	Feb 2007	6.5	No	4

* RAMALT = rectoanal mucosa-associated lymphoid tissue; ND = not done; Dx = diagnosed.

† Intensity and distribution of immunohistochemistry immunolabeling as described previously.²⁰

‡ Percentage of follicles with immunohistochemistry immunolabeling as described previously.²¹

§ Elk with CWD detected by antemortem RAMALT testing include 1 clinical suspect and 5 clinically normal elk.

The study included consideration of prion protein genotype in the study animals because a naturally occurring polymorphism in the gene *PRNP*, encoding the normal prion protein, is associated with relative incubation time in experimentally infected elk.¹⁶ The study also investigated the relationship of a positive antemortem rectal biopsy with disease stage as assessed by clinical signs and a previously described brain immunohistochemical scoring system.²⁰ Although fewer RAMALT follicles were typically present in biopsy samples obtained from Rocky Mountain elk older than 5 years, the test was used to identify live elk aged 3.5–6.5 years with late-stage clinical, early clinical, and preclinical CWD. Antemortem testing by biopsy of the rectal mucosa should be a suitable component of an integrated CWD management plan for captive elk.

Materials and methods

Samples

Biopsy of the rectal mucosa was performed in a herd of ranch-raised Rocky Mountain elk located in an area of north-central Colorado (the study ranch), where CWD is enzootic in free-ranging elk and deer. The study ranch was started in 2000 on 15 hectares of land with 21 elk (sources: 2 elk ranches in Colorado and an auction). Seven of these elk were purchased from a herd that 4 months later was depopulated because of a single confirmed case of CWD. The study ranch was placed under quarantine and was double fenced; however, the perimeter fence was occasionally visited by free-ranging elk, especially during rutting season. The first case of CWD on the study ranch was diagnosed in 2002 in a 3-year-old bull that had been purchased as a calf from the infected source ranch. As of March 2008, 12 cases of CWD had been diagnosed on the study ranch (Table 1).

In the first year of the study (October 2005–January 2006), antemortem rectal biopsies were obtained from each elk ($n = 41$) on the study ranch. Animals available for testing included 1 bull elk with evidence of clinical disease, 1 cow with mild weight loss and some behavioral changes, and 39 clinically normal elk (12 cows aged 3–14 years, 14 bulls aged 3–8 years, and 13 long yearlings aged 15–18 months, including 2 females and 11 males). Fifteen of these elk were sampled 2 or 3 times over this 4-month period to develop a preferred method for visualization of the tissue and optimal sample size and location. There was no evidence from examination of the animals on subsequent testing that the repeat biopsy sampling induced inflammation lasting more than a few days, and complete healing of the biopsy site occurred over 2–3 weeks, as evidenced by analysis of the tissue at necropsy. Four elk were removed following detection of PrP^{CWD} in RAMALT samples, 9 elk were euthanized for management reasons, and 1 elk was not available for testing in the second year of the study. The remaining 26 elk were tested using a single rectal biopsy collected between September 2006 and February 2007. Two elk with negative PrP^{CWD} RAMALT samples in the first year of the study had positive RAMALT findings in the second year; these cases are described below. One RAMALT-negative, clinically normal elk was culled for management reasons at the end of this sampling period, and 1 bull that had not been tested in either year of the program died from a fall. Elk with positive immunolabeling in biopsy samples and elk culled for management reasons were euthanized with an overdose of pentobarbital sodium and phenytoin sodium.^a Brain, retropharyngeal lymph node, palatine tonsil, and RAMALT were collected at the time of necropsy from all elk in the study.

Antemortem biopsy of the rectal mucosa

Elk were restrained in a hydraulic squeeze chute and positioned so that the rectum could be reached easily and the danger of being kicked was minimized. To relax the

rectal wall and enhance exposure of the rectal mucosa, a gloved hand covered with large animal obstetrical lubricating gel compounded with a topical anesthetic^b was inserted into the rectum approximately 10 cm and held stationary for 4–5 sec. The hand was then withdrawn. The index and middle fingers of the gloved hand were then used to vertically dilate the anus, thus exposing the lateral walls for biopsy. A second person using sterile, stainless-steel, curved blunt scissors (14 cm) and rat-toothed tissue forceps obtained an approximately 1.0 × 1.5 cm biopsy sample of the rectal mucosa starting at a distance approximately 1.0–2.0 cm anterior to the mucocutaneous junction. A small degree of bleeding occurred in some cases but was easily controlled by applying local digital pressure. No other adverse side effects were noted. Use of a head lamp by the surgeon greatly facilitated the procedure. All instruments were used once and then soaked for 1 hr in 50% household bleach (3.0% sodium hypochlorite) before discarding.

Immunohistochemical immunolabeling technique

Medulla at the level of the obex (referred to as *obex*), palatine tonsil, retropharyngeal lymph node, and rectal mucosa were assayed for PrP^{CWD} by immunohistochemistry (IHC) as described previously.²¹ Briefly, samples were routinely fixed in buffered formalin, processed, and embedded in paraffin blocks. Antigen retrieval included treatment with formic acid and hydrated autoclaving in citrate buffer. Immunohistochemistry immunolabeling was performed on an automated platform using anti-prion protein monoclonal antibody F99/97.6.1, alkaline phosphatase detection, and hematoxylin counterstaining.^c Positive control tissues (lymphoid tissue and obex) from confirmed cases of CWD were included with each run of 19 test slides. Negative control tissues were collected from elk with no known CWD exposure. PrP^{CWD} in the brain appeared as coarse, red, granular, or particulate deposits surrounding neurons and scattered in the neuropil. No deposits were observed in negative control brain. Lymphoid tissues were considered positive if follicles contained coarse, bright red, granular material. Follicles with a pale blue background and no coarse granular deposits were considered negative. No deposits were observed in the absence of primary antibody.

Disease stage determination

In addition to recording clinical signs and assessing the obex for spongiform change as described previously,²⁰ the stage of hindbrain pathology was assessed by scoring the obex (0–4) for the distribution and intensity of IHC immunolabeling as described previously.²⁰ Briefly, the obex was scored 0 if no PrP^{CWD} was detected in a single section. The obex was scored 1 if PrP^{CWD} deposits were restricted to the lower half of the dorsal motor nucleus of the vagus nerve (DMNV). PrP^{CWD} deposits filling the entire DMNV and the nucleus of the solitary tract with no immunolabeling of adjacent nuclei were considered grade 2. Relatively heavy immunolabeling of the DMNV and moderate immunolabeling in surrounding nuclei (the caudal portion of the nucleus of the spinal tract of the trigeminal nerve, the

ambiguous nucleus, the reticular formation, the hypoglossal nucleus, the olivary nuclei, and the accessory cuneate nucleus) was considered grade 3. Intense immunolabeling of the DMNV and the surrounding nuclei was considered grade 4. The total number of lymphoid follicles observed and the number considered positive were recorded for a single section made from each biopsy sample of rectal mucosa. Samples in which fewer than 10% of the follicles contained immunolabeling were considered RAMALT intensity score 1; samples with immunolabeling of ≥10% and <30% were considered score 2, ≥30% and <50% were considered score 3, and samples with ≥50% of the follicles containing PrP^{CWD} were considered RAMALT intensity score 4.

Genotype analysis

The open reading frame of the *PRNP* gene, encoding the prion protein precursor, was sequenced as described previously.²⁰ The deduced amino acid sequence¹⁵ for codon 132 is shown as methionine homozygote (MM), leucine homozygote (LL), or leucine/methionine heterozygote (LM).

Statistical analysis

SAS/INSIGHT for Windows^d was used to explore and analyze the observations made on antemortem rectal biopsies. Graphs for presentation were produced using the program Origin^e version 6.0.

Results

Study farm history

The study farm was established in 2000, and the first case of CWD was diagnosed 2 years later. Chronic wasting disease was diagnosed in 4 more elk before this biopsy study was initiated. These 5 cases included four 132MM homozygotes (3 purchased and 1 born on the ranch) and one 132LM purchased heterozygote. The heterozygous animal was 6 years of age at the time of death; age at death for the 132MM homozygotes ranged from 1.5 to 4.5 years. These cases are shown in Table 1. Of the 41 elk in the current study, 27 were 132MM, 12 were 132LM, and 1 was 132LL. One elk with clinical signs suggestive of CWD and 5 clinically normal elk were identified as CWD suspects based on RAMALT testing; these cases are described below. One 2.9-year-old 132MM elk died from a fall and was diagnosed with CWD by postmortem analysis; this animal had not been tested by RAMALT sampling.

Antemortem testing and disease staging of elk

Case 1. Case 1 was a 5-year-old bull (Y167; Table 1) with clinical signs consistent with late-stage CWD. Clinical signs included those associated with respiratory distress, weight loss, grinding of the teeth, and excessive salivation. Antemortem biopsies of the lymphoid tissues were collected from the nictitating

membrane (Fig. 1A) and rectal mucosa (Fig. 1B); the tissues had similar IHC immunolabeling patterns, consistent with those reported for samples collected from necropsy specimens.²¹ Because of the relative ease of collecting rectal tissue biopsies, only RAMALT was collected from the other elk in the present study. The bull was euthanized. At necropsy, gross lesions included emaciation, serous atrophy of fat, and bronchopneumonia. Immunohistochemistry immunolabeling in the obex was scored as 4. Spongiform degeneration was evident within the DMNV and surrounding nuclei, confirming the diagnosis of CWD. Immunohistochemistry immunolabeling was observed in follicles of the palatine tonsil and retropharyngeal lymph node, and also in 52 (82.5%) of 63 RAMALT follicles.

Case 2. A 5-year-old cow (B162; Table 1) displayed subtle signs suggestive of CWD, including mild weight loss and behavioral changes, such as seeking solitude and mild aggression. The behavioral changes were noticed by the owners but could not be confirmed by the attending author (T. R. S.). In the absence of unequivocal signs, the cow was considered to be in the preclinical phase of the disease for the purposes of this study. Immunohistochemistry immunolabeling was observed in 1 (25%) of 4 RAMALT follicles in an antemortem biopsy of the rectal mucosa. At postmortem examination, the only gross finding was the minimal presence of adipose tissue. Examination of the rectum revealed a small healing area where the antemortem biopsy had been taken 10 days previously. Immunohistochemistry immunolabeling of the obex was similar to the distribution and intensity seen in case 1 and was assigned a score of 4. Spongiform degeneration was found in the DMNV and adjacent nuclei of the brain stem. Immunohistochemistry immunolabeling was observed in follicles of the palatine tonsil and retropharyngeal lymph node, and in 23 (71.9%) of 32 RAMALT follicles.

Histopathological examination of the site of the biopsy revealed a small area of the rectum characterized by loss of rectal crypt mucosa covered by a single layer of rectal epithelial cells. A moderate degree of fibroplasia was present in the bed of this defect. Only a few neutrophils were observed in the healing region of the rectal mucosa. The RAMALT follicles were not found under the healing defect of rectal mucosa.

Case 3. Immunohistochemistry immunolabeling was detected in 10 (66.7%) of 15 RAMALT follicles from a biopsy of the rectal mucosa collected from a clinically normal 4.5-year-old bull (OR4L; Table 1). At postmortem examination, the bull was in good body condition. Immunohistochemistry immunolabeling of the obex was scored a 3. Mild

spongiform degeneration was found in the DMNV but not in the adjacent nuclei. Immunohistochemistry immunolabeling was observed in follicles of the palatine tonsil and retropharyngeal lymph node, and in a total of 184 (68.4%) of 269 RAMALT follicles as the sum of 3 sections collected from different areas of the rectal tissue. Examination of the rectum revealed no lesion where the biopsy had been taken 3 weeks prior to euthanasia.

Case 4. Immunohistochemistry immunolabeling was detected in 27 (60%) of 45 RAMALT follicles in a biopsy sample of rectal mucosa from a clinically normal 4.5-year-old bull (OR7L; Table 1). The owners requested a second biopsy because of the apparent health of this bull. Immunohistochemistry immunolabeling in the second biopsy sample was observed in 21 (55.3%) of 38 RAMALT follicles. The bull was found to be in good body condition at postmortem examination. Based on IHC immunolabeling, the obex was scored 3. Mild spongiform degeneration was found in the DMNV but not in adjacent nuclei. Immunohistochemistry immunolabeling was observed in follicles of the palatine tonsil and retropharyngeal lymph node, and in 29 (85.3%) of 34 RAMALT follicles.

Examination of the rectum revealed 2 small healing areas where the biopsies had been taken 7 and 10 days prior to euthanasia (Fig. 2A). These areas were characterized by total loss of mucosa with a moderate degree of fibroplasia within the submucosa. A moderate number of neutrophils were present on the surface and within the fibroplastic bed of the defect (Fig. 2B).

Case 5. Cow OR6L (Table 1) was a large animal with no apparent clinical signs when sampled at 5.5 years of age in November 2005 and when sampled again at 6.5 years of age in January 2007. Immunohistochemistry immunolabeling was not observed in any of the 50 RAMALT follicles examined in the November 2005 biopsy samples (1 sample with 20 follicles and 1 sample with 30 follicles), but was observed 14 months later in 14 (58.3%) of 24 RAMALT follicles in the biopsy sample collected in January 2007. A fourth biopsy was requested by the owners because of the apparent health of the cow; IHC immunolabeling was observed in 8 (53.3%) of 15 RAMALT follicles. At postmortem examination, this cow was in excellent body condition. The obex was scored a 3, based on the widespread but moderate deposits of PrP^{CWD}. Mild spongiform degeneration was found in the DMNV but not in adjacent nuclei. The palatine tonsil and retropharyngeal lymph node contained PrP^{CWD} deposits. Examination of the rectum revealed 2 small healing defects where the biopsies had been taken 7 and 14 days prior to euthanasia; these

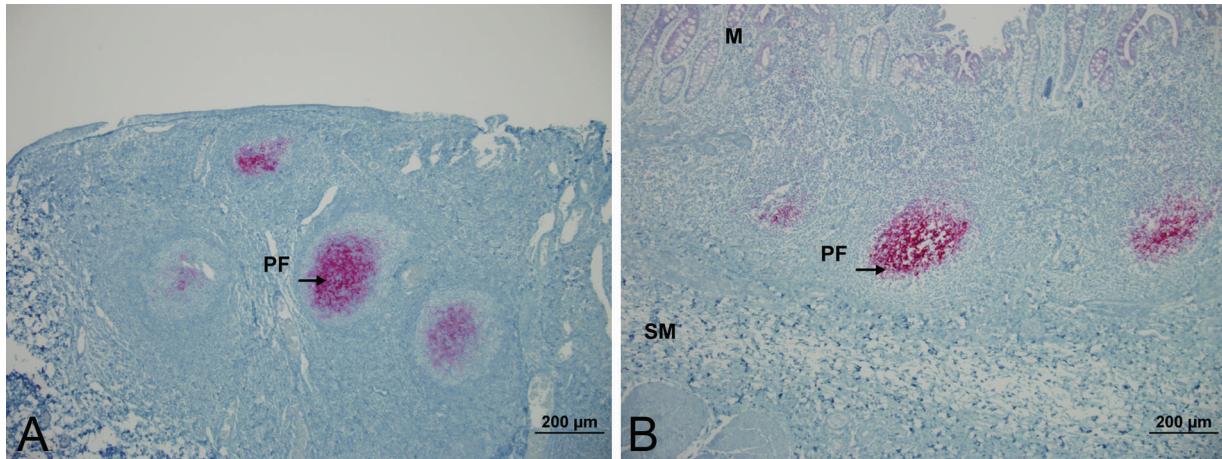

Figure 1. Photomicrograph of lymphoid follicles in the third eyelid of an elk with CWD. **A**, note the bright red chromogen deposition filling one of the PrP^{CWD}-positive lymphoid follicles (PF). Note 3 more follicles with minimal accumulation of red chromogen. Immunohistochemical immunolabeling: streptavidin–alkaline phosphatase method. Hematoxylin/bleuing counterstain. Bar = 200 µm. **B**, note the bright red chromogen deposition in the PF. M = mucosa; SM = submucosa. Immunohistochemical immunolabeling: streptavidin–alkaline phosphatase method. Hematoxylin/bleuing counterstain. Bar = 200 µm.

appeared histologically similar to those described above.

Case 6. Immunohistochemistry immunolabeling was observed in 3 (100%) of 3 RAMALT follicles in a biopsy sample of rectal mucosa obtained from a clinically normal 6.5-year-old bull (W400; Table 1) in February 2007. This bull had been sampled in January 2006, at which time IHC immunolabeling was not observed in 10 RAMALT follicles examined. The bull was not euthanized following the positive biopsy sample; the animal died in July 2007. At postmortem examination, this bull was emaciated.

Intense widespread deposits of PrP^{CWD} were observed in the obex (grade 4). Spongiform degeneration was found in the DMNV and adjacent nuclei. In addition to the rectal biopsy findings, IHC immunolabeling was also observed in the palatine tonsil and retropharyngeal lymph node. Postmortem examination of the rectum revealed no evidence of the biopsy.

Elk with no detectable PrP^{CWD} in RAMALT samples. Immunohistochemistry immunolabeling was not observed in RAMALT follicles obtained by antemortem rectal biopsy from any of the other elk

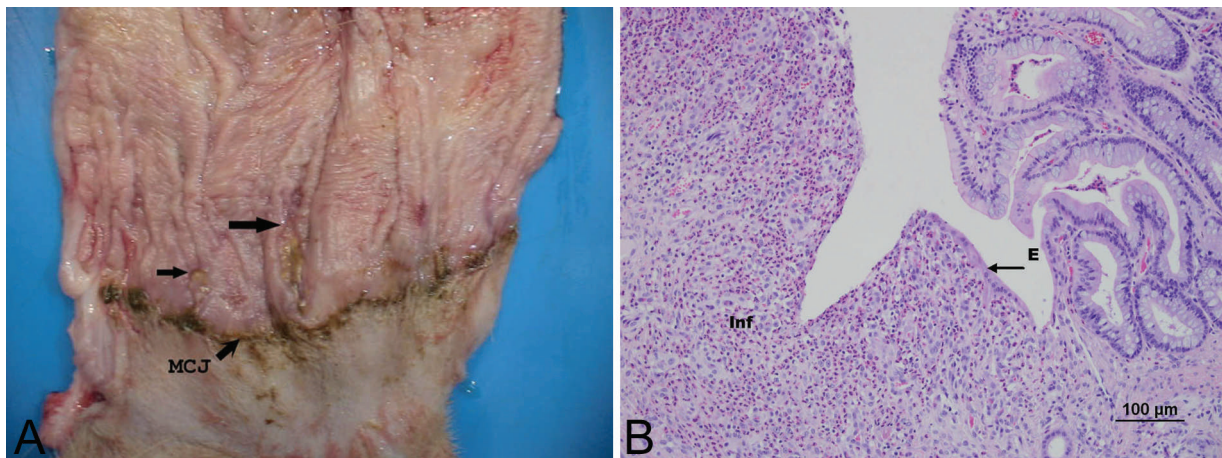

Figure 2. **A**, gross photograph of the rectal mucosa of an elk. Note the dark line, the mucocutaneous junction (MCJ), at the intersection of the rectal mucosa (top of photograph) and the epithelium of the rectum (bottom of photograph). Two defects are visible, representing the 2 biopsy sites. The first is the location where a biopsy was taken 10 days prior to euthanasia (small arrow), and the larger one was taken 7 days prior to euthanasia (large arrow). **B**, photomicrograph of the rectal mucosa of an elk 7 days following biopsy. Note the absence of mucosa and the presence of fibroplasia of the submucosa and neutrophilic infiltration (Inf) within the bed and on the surface of the biopsy site. Note that the enterocytes are beginning to cover the surface of the area around the margins (E). Hematoxylin and eosin immunolabeling. Bar = 100 µm.

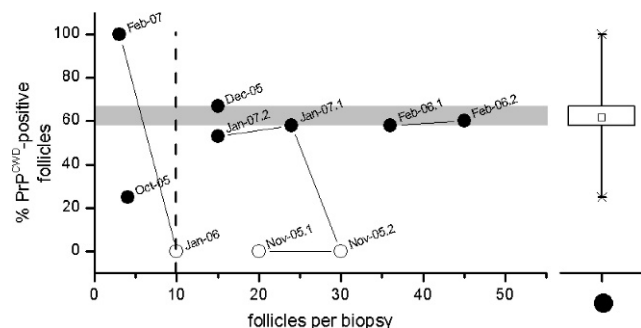

Figure 3. The percent of follicles in which PrP^{CWD} was detected varied with the number of follicles present per rectal biopsy in 5 cull-positive elk. Data shown are the antemortem detection (●) or nondetection (○) of PrP^{CWD} in rectal biopsies obtained from cull-positive elk; all elk in this group were MM132 for the PRNP genotype at codon 132. Lines sequentially connect biopsies obtained from the same animal, as indicated by the sampling times (month-year.sample; sample indicates order if more than 1 biopsy collected per time period). The vertical dashed line offsets data outside of the interquartile range (gray horizontal box) from those within the interquartile range, as determined by the box-and-whisker plot of the first positive biopsy for 5 elk.

during the study period. Eleven elk with negative RAMALT findings were culled to reduce the size of the herd. These elk were found to be PrP^{CWD} negative in samples of obex, retropharyngeal lymph node, and palatine tonsil; this group included nine 132MM and two 132LM elk between the ages of 4.5 and 10.5 years. Twenty-four elk remained alive at the end of the study period. The CWD status of these elk will not be known until they are culled; thus, sensitivity and specificity of antemortem biopsy of the rectal mucosa for detection of PrP^{CWD} cannot be determined for this herd at this time.

Observations on factors affecting the number of RAMALT follicles present for evaluation in a biopsy of rectal mucosa

Antemortem RAMALT evaluation. Rectal biopsies were collected antemortem from 40 elk (25 bulls and 15 cows) with no unequivocal clinical signs suggestive of CWD during the winter of 2005–2006. Bull elk had a narrower age range of 1.5–8.5 years (median: 3.5 years) in comparison with the age range of the cow elk (1.5–14.5 years; median: 6.0 years). Bull elk represented 62.5% of the population examined at this time. The frequencies of PRNP codon 132 genotypes (MM/LM/LL) within the bull elk population were 19:6:0, and in the cow elk population were 8:6:1. The single 132LL elk, a 14.5-year-old cow, was the oldest animal examined.

Of the 5 preclinical RAMALT-positive elk cases described above, PrP^{CWD} had been detected in antemortem rectal biopsy samples (Fig. 3, filled circles) but not detected (open circles) in the initial rectal biopsy samples collected 1 year earlier from 2 of

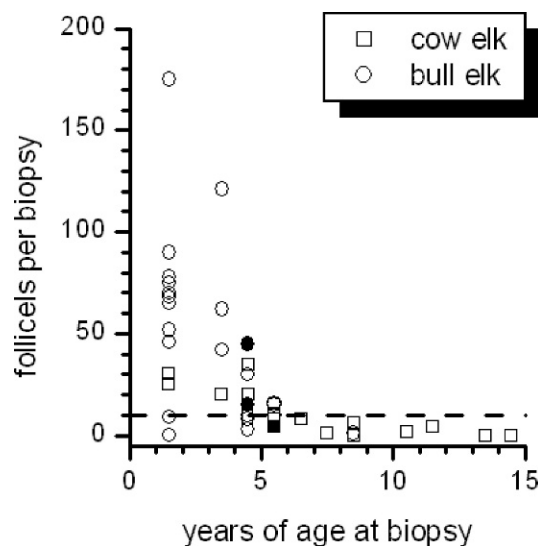

Figure 4. Relationship of the number of RAMALT follicles observed per rectal biopsy to an animal's age in a captive herd of elk. Data are presented as the antemortem detection (closed symbols) or nondetection (open symbols) of PrP^{CWD} in the initial rectal biopsy obtained from 15 cow elk (squares) and 25 bull elk (circles) during the winter of 2005–2006. Note the inverse relationship of follicle number per biopsy and animal age. Most rectal biopsies obtained from animals younger than 5 years contained at least 10 follicles (horizontal dashed line), whereas the number of follicles per biopsy was fewer than 10 for most animals older than 5 years.

these animals, even though a similar or larger number of follicles were present for evaluation in each biopsy sample. A first approximation of the percent of observed RAMALT follicles per rectal biopsy in which PrP^{CWD} could be detected in the culled preclinical elk was $62\% \pm 27\%$ (mean \pm SD; $n = 5$ elk; Fig. 3, box plot), the variation from which was minimal in biopsies having more than 10 follicles available for examination.

The relationship between the number of RAMALT follicles present within a biopsy section (follicles per biopsy) and an elk's age is shown in Figure 4 for the first rectal biopsy sample obtained from 40 clinically normal elk during the winter of 2005–2006 (the bull with clinical signs of CWD was excluded from this analysis). Under the field conditions of this study, fewer follicles were present for evaluation within rectal biopsies obtained from older elk; in fact, most rectal biopsies from animals older than 5 years had fewer than 10 RAMALT follicles present for evaluation. The appearance of this inverse relationship of follicles per biopsy with animal age was the same for the results from biopsies obtained from the elk remaining in the winter of 2006–2007 (data not shown). Furthermore, there was no obvious difference between 132MM and 132LM genotypes (data not shown).

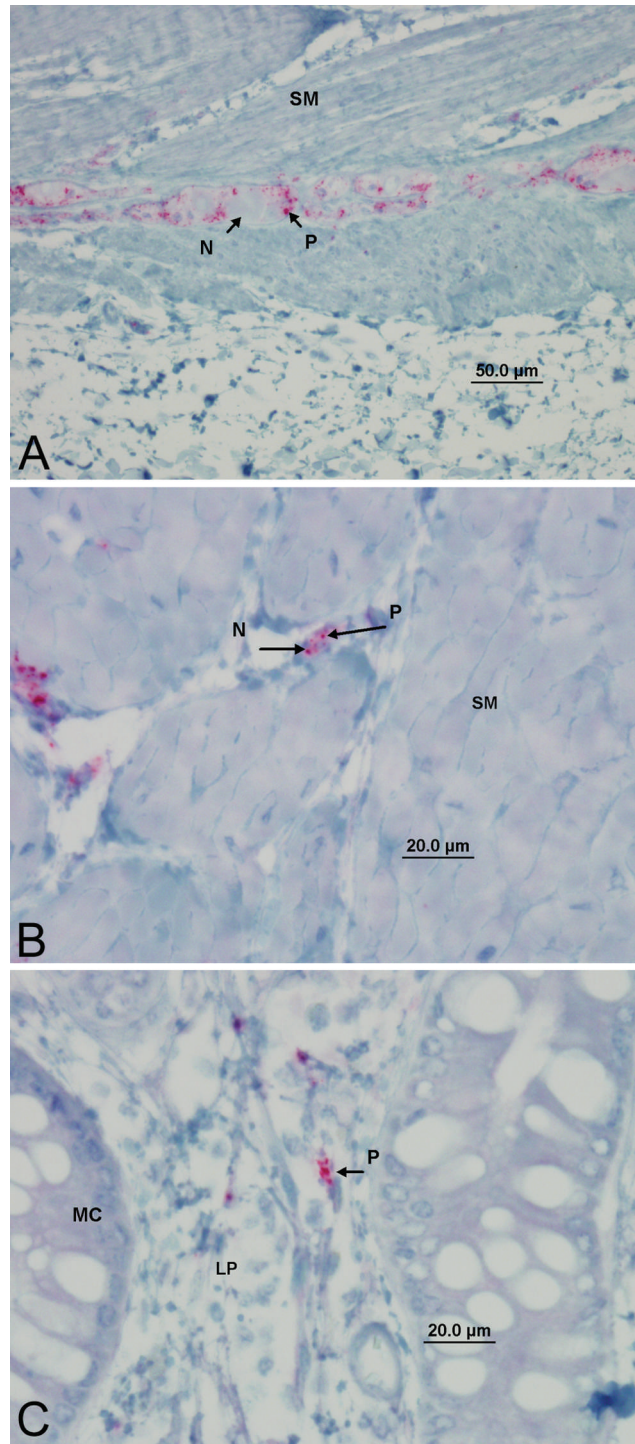

Figure 5. A, photomicrograph of a small group of myenteric neurons within the rectum of an elk with CWD. Note the positive (P) bright red chromogen granules surrounding myenteric neurons (N) located in a ganglion between bundles of smooth muscle (SM). Immunohistochemical immunolabeling: streptavidin–alkaline phosphatase method. Hematoxylin/bluing counterstain. Bar = 50 μ m. B, photomicrograph of the rectum of an elk with CWD. Note the nonmyelinated nerve (N) containing an aggregate of positive (P) bright red chromogen granules. The nerve is located between smooth muscle bundles (SM) of the rectal wall.

Postmortem RAMALT evaluation. A total of 3 to 6 full-thickness sections of rectum, starting at the mucocutaneous junction and progressing anterior for a distance of 10 cm, were prepared from tissue collected at necropsy from 1 clinical case (Y167) and 2 preclinical cases (B162 and OR7L) in order to compare the number of RAMALT follicles present within a biopsy between sampling locations. The number of RAMALT follicles observed within 1–3 cm of the mucocutaneous junction ranged from 34–67 per biopsy but were rarely present in samples more than 3 cm anterior to the mucocutaneous junction. Within the initial antemortem rectal biopsies from these elk, 4, 15, and 45 RAMALT follicles per biopsy were observed. The increased number of follicles in these 3 antemortem biopsies probably represents improved technique over the course of the project, underscoring the impact of biopsy collection technique (location, size, and depth) on the number of RAMALT follicles likely to be present for evaluation.

Additional observations of IHC immunolabeling in biopsies of the rectal mucosa

In addition to the presence of IHC immunolabeling within RAMALT follicles, bright red chromogen deposits were also observed near the periphery of neurons (Fig. 5A). A few small, bright red chromogen deposits could be found in nonmyelinated nerves (Fig. 5B). In addition, bright red chromogen deposits could be found in the loose connective tissue of the lamina propria near rectal mucosal cells (Fig. 5C). Some or all of these immunolabeling patterns were observed in the clinical elk and the 5 preclinical elk in this study.

Discussion

Antemortem diagnosis of ovine scrapie is performed by biopsy of lymphoid tissue from palatine tonsil,¹³ nictitating membrane,¹² and rectal mucosa.^{3,4} The disease-associated isoform of the ovine prion protein is typically detectable in lymphoid tissue by IHC immunolabeling at approximately one third to one half of the incubation period, and thus is

←

Immunohistochemical immunolabeling: streptavidin–alkaline phosphatase method. Hematoxylin/bluing counterstain. Bar = 20 μ m. C, photomicrograph of the rectum of an elk with CWD. Note the positive (P) bright red chromogen granules within the lamina propria (LP) and near rectal mucosal cells (MC). Immunohistochemical immunolabeling: streptavidin–alkaline phosphatase method. Hematoxylin/bluing counterstain. Bar = 20 μ m.

considered a reasonable marker for preclinical scrapie disease in sheep.²⁴

Similarly, preclinical accumulation of PrP^{CWD} in palatine tonsil and retropharyngeal lymph node is considered a reliable marker for preclinical CWD disease in mule deer.^{12,13,20,22,23} Experimental oral infection of mule deer resulted in PrP^{CWD} accumulation in alimentary tract-associated lymphoid tissues (retropharyngeal lymph node, palatine tonsil, Peyer patches of the small intestine, and mesenteric lymph nodes) as early as 42 days after inoculation.¹⁹

The pathogenesis of CWD in elk is less well defined. PrP^{CWD} was detected in brain and lymph nodes (68%), nodes only (19%), and brain only (13%) in a sample of 226 naturally infected captive elk.²⁰ If PrP^{CWD} accumulates in RAMALT follicles at a frequency similar to that in the retropharyngeal lymph node, the relatively high number of CWD-infected elk with PrP^{CWD} restricted to the central nervous system will limit the sensitivity of RAMALT testing as an antemortem test for CWD diagnosis in preclinical animals. In the current study, biopsy-negative animals culled for herd management reasons were also negative by postmortem examination of obex and retropharyngeal lymph node. The remaining elk in this facility will be monitored by annual RAMALT testing and complete necropsies when culled. Larger studies of hunter-harvested elk and elk removed from infected herds will be performed to determine the sensitivity of RAMALT testing in elk.

The age of the animal might also affect the design of diagnostic testing protocols. In this study, numerous RAMALT follicles were present in the rectal biopsy samples obtained antemortem from elk ≤ 5 years old, but fewer follicles were present in biopsy samples obtained from elk ≥ 6 years old. Thus, the number of follicles present per biopsy sample appeared to decline with age in this herd of elk and is similar to the findings of a previous study on postmortem samples.²¹ Although the minimum number of follicles necessary for an accurate test is not known, the RAMALT follicle number in this study was adequate for detection of PrP^{CWD} in 1 clinical elk and 5 preclinical elk between 4.5 and 6.5 years of age, which is the typical age of ranch-raised elk with CWD.

The low numbers of follicles found occasionally in young animals were believed to be attributable to the experience of the person taking the biopsy samples. Even though the biopsy technique is relatively easy, there was a learning curve. For example, one problem encountered initially was animal straining with mechanical anal dilation. This caused protrusion of the rectal mucosa, increasing the chance that the biopsy would be collected further anterior to the mucocutaneous junction than intended.

In this study, approximately 60% of the RAMALT follicles were PrP^{CWD} positive in biopsies containing at least 10 follicles. The extent to which this approximation depends on the epidemiology of this particular outbreak is not known; CWD was observed 5 years after introduction of elk from an infected herd into this presumed naïve herd, and antemortem rectal biopsy sampling was performed 3 years after the first of the purchased animals developed clinical disease. Herds with more recent introduction of infected animals or long-term housing of infected animals may have other characteristics. Nonetheless, the proportions of positive RAMALT follicles observed in the present antemortem study in which at least 10 follicles per biopsy were present for evaluation are quite similar to the proportions previously reported for RAMALT samples collected at necropsy from 2 other ranch-raised herds of elk.²¹

The interval between infection and the appearance of PrP^{CWD} in the RAMALT of elk is not known, but disease progression appears to be highly variable and can be rapid in some cases. In this herd, 1 animal was diagnosed with CWD as early as 1.5 years, and 1 animal progressed from having no apparent clinical signs of CWD but a positive rectal biopsy in January 2007 to having clinical disease and an obex IHC score of 4 by July of that year. PrP^{CWD} was not observed within rectal biopsy samples from 2 of the 5 cull-positive cases collected in the previous year, even though 10 or more follicles were evaluated in those samples. The observation that 2 of these animals had obex IHC scores of 3 or 4 within a year after converting to a positive rectal biopsy suggests that involvement of the RAMALT occurs relatively late in disease progression within elk, especially when compared with scrapie in sheep.

No PRNP genotype is protective in experimental disease,¹⁶ and CWD was diagnosed in wild elk of genotype frequencies in proportion to their abundance in the sampled population.¹⁷ However, PRNP genotype was associated with a prolonged incubation period in experimentally infected elk.⁷ If a lag time in development of clinical signs is associated with a delay in the onset of lymphoid tissue PrP^{CWD} accumulation in natural disease, PRNP genotype will need to be considered when developing testing protocols for Rocky Mountain elk.

In spite of the potential limitations, identification of infected herds by whole-herd screening using biopsy of the rectal mucosa should be a useful adjunct to federal and state control programs. Rectal biopsies can be performed in elk under restraint conditions currently used for artificial insemination, and the procedure can be done with disposable instrumentation. This technique may prove to be

useful in preventing movement of infected clinically normal animals from herds of unknown CWD status if they are tested prior to movement. Risk factors for transmission of CWD in farmed herds in Canada included exposure to elk that died of CWD or developed clinical signs²; if identification and prompt removal of elk earlier in disease reduce transmission efficiency, rectal biopsies may be useful in management of infected herds. It will be imperative for producers to understand that a negative test cannot be interpreted to mean that the elk is not infected; a biopsy-negative elk may be in an early stage of infection with the CWD agent before the detectable accumulation of PrP^{CWD} in RAMALT and other lymphoid tissues,²¹ or it may represent one of the 13% of animals in which detection of peripheral PrP^{CWD} prior to accumulation in the central nervous system is not possible.²⁰

In addition to their value in regulatory programs, antemortem tests using minimally invasive methods have value in experimental studies of CWD pathogenesis and transmission in elk. The distribution of PrP^{CWD} in the neural and extraneural tissues of naturally infected elk at early stages of disease can be examined in animals identified through live animal testing. In this study, the finding of bright red chromogen deposits indicative of PrP^{CWD} on the periphery of enteric neurons, nonmyelinated nerves located within the intestinal submucosa, and loose connective tissue of the lamina propria in the clinical and preclinical elk examined in this study is extremely interesting. The accumulation of PrP^{CWD} on the periphery of enteric neurons is similar to the deposition observed around neurons of the central nervous system, suggesting that PrP^{CWD} also accumulates in and around these peripheral neurons of the intestinal tract early in disease. Similar findings have been described in studies of the pathogenesis in sheep and mule deer.^{1,4,8–11,18,19}

Prospective studies on captive and free-ranging elk using this technique are in progress. These studies will delineate the diagnostic sensitivity and specificity of RAMALT screening as a method for identification of infected elk herds as part of an integrated management program to reduce the incidence of CWD in Rocky Mountain elk.

Acknowledgements

The authors thank Dennis and Stephanie White (owners of Velvet Ridge Elk Ranch, Fort Collins, CO) for allowing us to biopsy their elk and for providing assistance with handling the elk and recording data. The authors also thank Denise Spraker, Troy Spraker, Sandra Spraker, Michael Lavallo, Justin Fischer, Patrick Burke, Tara Rudy, Heidi VanRackel, and Scott Leach for assisting with biopsy collection and data recording, and Robert Zink for

embedding and cutting biopsy samples. Bruce Cummings provided immunohistochemical immunolabeling of the tissues. This project was supported in part by USDA ARS/ADRU Specific Cooperative Agreement 58-5348-2-0678 and the Colorado State University Diagnostic Laboratory, College of Veterinary Medicine and Biomedical Sciences, Colorado State University, Fort Collins, CO. Mention of trade names or commercial products in this article is solely for the purpose of providing specific information and does not imply recommendation or endorsement by the U.S. Department of Agriculture.

Sources and manufacturers

- a. Beuthanasia-D Special®, Schering-Plough Animal Health Corp., Union, NJ.
- b. 3% methylcellulose base with 2% lidocaine, Veticare Pharmaceuticals, Templeton, CA.
- c. Ventana Medical Systems Inc., Tucson, AZ.
- d. SAS 9.1.3, SAS Institute Inc., Cary, NC.
- e. Microcal Software Inc., Northampton, MA.

References

1. Andreoletti O, Berthon P, Marc D, et al.: 2000, Early accumulation of PrP^{Sc} in gut-associated lymphoid and nervous tissues of susceptible sheep from a Romanov flock with natural scrapie. *J Gen Virol* 81:3115–3126.
2. Argue CK, Ribble C, Lees VW, et al.: 2008, Epidemiology of an outbreak of chronic wasting disease on elk farms in Saskatchewan. *Can Vet J* 48:1241–1248.
3. Baeten LA, Powers BE, Jewell JE, et al.: 2007, A natural case of chronic wasting disease in a free-ranging moose (*Alces alces shirasi*). *J Wildl Dis* 43:309–314.
4. Caplazi PA, O'Rourke KI, Wolf C, et al.: 2004, Biology of PrP-Sc accumulation in two natural scrapie-infected sheep flocks. *J Vet Diagn Invest* 16:489–496.
5. Espenes A, Press CM, Landsverk T, et al.: 2006, Detection of PrP-Sc in rectal biopsy and necropsy samples from sheep with experimental scrapie. *J Comp Pathol* 134:115–125.
6. Gonzalez L, Jeffrey M, Siso S, et al.: 2005, Diagnosis of preclinical scrapie in samples of rectal mucosa. *Vet Rec* 156:846–847.
7. Hamir AN, Gidlewski T, Spraker TR, et al.: 2006, Preliminary observations of genetic susceptibility of elk (*Cervus elaphus nelsoni*) to chronic wasting disease by experimental oral inoculation. *J Vet Diagn Invest* 18:110–114.
8. Heggebo R, Press CM, Gunnes G, et al.: 2000, Distribution of prion protein in the ileal Peyer's patch of scrapie-free lambs and lambs naturally and experimentally exposed to the scrapie agent. *J Gen Virol* 81:2327–2337.
9. Heggebo R, González L, Press CM, et al.: 2003, Disease-associated PrP in the enteric nervous system of scrapie-affected Suffolk sheep. *J Gen Virol* 84:1327–1338.
10. Heggebo R, Press CM, Gunnes G, et al.: 2003, Detection of PrP^{Sc} in lymphoid tissues of lambs experimentally exposed to the scrapie agent. *J Comp Pathol* 128:172–181.
11. Heggebo R, Press CM, Gunnes G, et al.: 2002, Distribution and accumulation of PrP in gut-associated and peripheral lymphoid tissue of scrapie-affected Suffolk sheep. *J Gen Virol* 83:479–489.
12. Hibler CP, Wilson KL, Spraker TR, et al.: 2003, Field validation and assessment of an enzyme-linked immunosorbent assay for detecting chronic wasting disease in mule deer (*Odocoileus hemionus*), white-tailed deer (*Odocoileus virginia-*

- mus*), and Rocky Mountain elk (*Cervus elaphus nelsoni*). J Vet Diagn Invest 15:311–319.
13. Miller MW, Williams ES: 2002, Detection of PrPCWD in mule deer by immunohistochemistry of lymphoid tissues. Vet Rec 151:610–612.
14. O'Rourke KI, Baszler TV, Besser TE, et al.: 2000, Preclinical diagnosis of scrapie by immunohistochemistry of third eyelid lymphoid tissue. J Clin Microbiol 38:3254–3259.
15. O'Rourke KI, Besser TE, Miller MW, et al.: 1999, PrP genotypes of captive and free-ranging Rocky Mountain elk (*Cervus elaphus nelsoni*) with chronic wasting disease. J Gen Virol 80:2765–2769.
16. O'Rourke KI, Spraker TR, Zhuang D, et al.: 2007, Elk with a long incubation prion disease phenotype have a unique PrPd profile. NeuroReport 18:1935–1938.
17. Perucchini M, Griffin K, Miller MW, et al.: 2008, PrP genotypes of free-ranging wapiti (*Cervus elaphus nelsoni*) with chronic wasting disease. J Gen Virol 89:1324–1328.
18. Sigurdson CJ, Spraker TR, Miller MW, et al.: 2001, PrPCWD in the myenteric plexus, vagosympathetic trunk and endocrine glands of deer with chronic wasting disease. J Gen Virol 82:2327–2334.
19. Sigurdson CJ, Williams ES, Miller MW, et al.: 1999, Oral transmission and early lymphoid tropism of chronic wasting disease PrPres in mule deer fawns (*Odocoileus hemionus*). J Gen Virol 80:2757–2764.
20. Spraker TR, Balachandran A, Zhuang D, et al.: 2004, Variable patterns of PrP-CWD distribution in obex and cranial lymphoid tissues of Rocky Mountain elk with nonclinical chronic wasting disease. Vet Rec 155:295–302.
21. Spraker TR, Gidlewski TL, Balachandran A, et al.: 2006, Detection of PrPCWD in postmortem rectal lymphoid tissues in Rocky Mountain elk (*Cervus elaphus nelsoni*) infected with chronic wasting disease. J Vet Diagn Invest 18:553–557.
22. Spraker TR, Miller MW, Williams ES, et al.: 1997, Spongiform encephalopathy in free-ranging mule deer (*Odocoileus hemionus*), white-tailed deer (*Odocoileus virginianus*) and Rocky Mountain elk (*Cervus elaphus nelsoni*) in north-central Colorado. J Wildl Dis 33:1–6.
23. Spraker TR, Zink RR, Cummings BA, et al.: 2002, Distribution of protease-resistant prion protein and spongiform encephalopathy in free-ranging mule deer (*Odocoileus hemionus*) with chronic wasting disease. Vet Pathol 39:546–556.
24. van Keulen LJM, Schreuder BEC, Meloen RH, et al.: 1996, Immunohistochemical detection of prion protein in lymphoid tissues of sheep with natural scrapie. J Clin Microbiol 34:1228–1231.
25. Wild MA, Spraker TR, Sigurdson CJ, et al.: 2002, Preclinical diagnosis of chronic wasting disease in captive mule deer (*Odocoileus hemionus*) and white-tailed deer (*Odocoileus virginianus*) using tonsillar biopsy. J Gen Virol 83:2629–2634.
26. Williams ES, Young S: 1980, Chronic wasting disease of captive mule deer: a spongiform encephalopathy. J Wildl Dis 16:89–98.
27. Williams ES, Young S: 1982, Spongiform encephalopathy of Rocky Mountain elk. J Wildl Dis 18:465–471.
28. Wolfe LL, Spraker TR, Gonzalez L, et al.: 2007, PrPCWD in rectal lymphoid tissue of deer (*Odocoileus* spp.). J Gen Virol 88:2078–2082.